

Content available at: <https://www.ipinnovative.com/open-access-journals>

IP Archives of Cytology and Histopathology Research

Journal homepage: <https://www.achr.co.in/>

Case Report

Osteopetrosis presenting as Leukoerythroblastosis in 4 month old patient: A case report

Ranjana Hawaldar^{1,*}, Shana Nikhat Khan¹

¹Dept. of Pathology, Sampurna Sodani Diagnostic Clinic, Indore, Madhya Pradesh, India



ARTICLE INFO

Article history:

Received 24-07-2023

Accepted 17-08-2023

Available online 30-10-2023

Keywords:

Leukoerythroblastosis

Osteopetrosis

Hepatosplenomegaly

Hematopoiesis

ABSTRACT

Osteopetrosis, is also known as marble bone disease or the Albers Schonberg disease. It is an extremely rare inherited disease. The disease results due to defective resorption of bone by the osteoclasts. This causes bone mass to increase accompanied by decreased hematopoietic tissue, causing extramedullary hematopoiesis. The clinical and radiological assessment plays an important role in diagnosis of infantile osteopetrosis. Clinical symptoms range from asymptomatic adults to life threatening condition in infants. We report a 4-month-old female patient with infantile osteopetrosis presenting with leukoerythroblastic blood picture and hepatosplenomegaly. This case highlights the importance of hematological findings, radiographic and genetic analysis for diagnosis of osteopetrosis.

This is an Open Access (OA) journal, and articles are distributed under the terms of the [Creative Commons Attribution-NonCommercial-ShareAlike 4.0 License](https://creativecommons.org/licenses/by-nc-sa/4.0/), which allows others to remix, tweak, and build upon the work non-commercially, as long as appropriate credit is given and the new creations are licensed under the identical terms.

For reprints contact: reprint@ipinnovative.com

1. Introduction

Osteopetrosis is also known as “Albers-Schonberg disease” or “marble bone disease”. It is a rare autosomal recessive disorder in which there are defects in osteoclastic function, resulting in failure of removal of bony trabeculae and decreased marrow space.¹ This disease genetically and clinically presents with increased bone density. Clinical symptoms range from asymptomatic adults to life threatening condition in infants. Incidence of autosomal recessive osteopetrosis is estimated to be about 1 in 250,000 births while the dominant form has an incidence of 1 in 20,000 births.^{2,3}

Leukoerythroblastic blood picture is characterized by presence of immature white cells like metamyelocytes, myelocytes and nucleated red cells. This is observed in myelofibrosis, metastasis and in hemolytic anemia.⁴

We report a 4 month old female patient with osteopetrosis presenting with leukoerythroblastic blood picture and hepatosplenomegaly. Patient underwent all laboratory & imaging investigations at our centre.

2. Case Report

We report a case of 4- month old female infant, born at term to non- consanguinous parents, who presented to a private clinic with complaints of cough, cold & persistent bulging of the anterior fontanelle. Her developmental milestones were mildly delayed. Her weight and height were 3.85 kilograms and 57 cms respectively. The child was immunized for age. There was no family history of similar illness.

On examination, the infant had pallor and frontal bossing with mild hepatosplenomegaly, both palpable 5 cms below the respective costal margins. The rest of the systems were within normal limits.

Laboratory studies demonstrated an elevated LDH of 1387 units/L (normal range 163-452 units/L). A complete blood count performed at that time showed anemia

* Corresponding author.

E-mail address: drranjana@sampurnadiagnostics.com (R. Hawaldar).

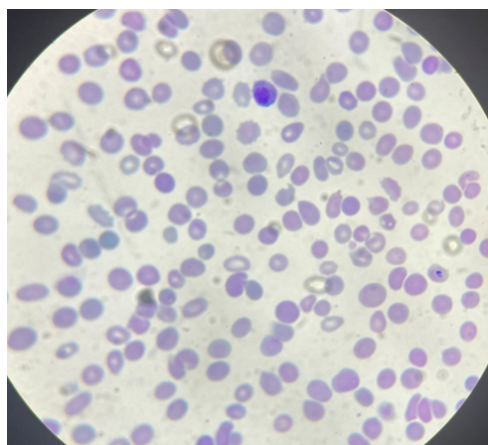

Fig. 1: (power 100x): Peripheral smear showing Nucleated RBC's with polychromasia

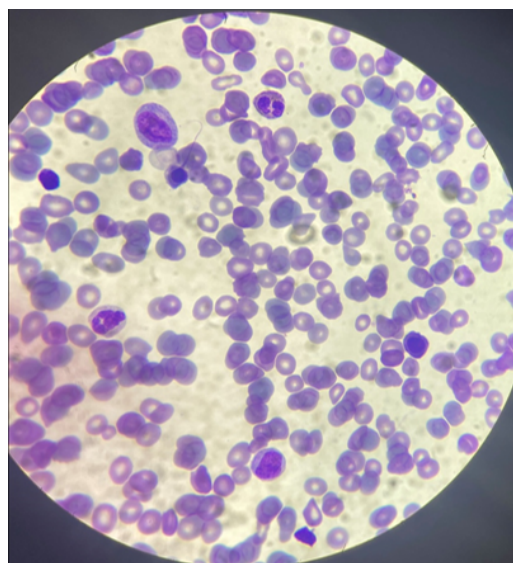

Fig. 2: (power 100x): Peripheral smear showing left shift up to promyelocytes



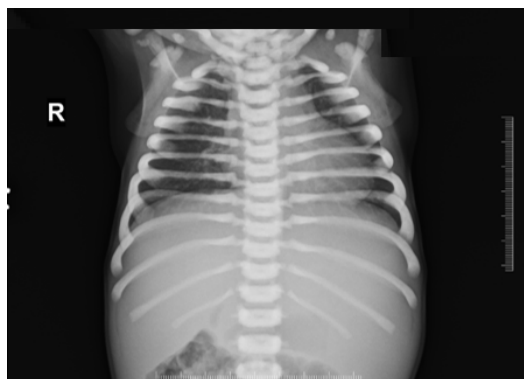

Fig. 3: X-ray chest AP view showing increased density of bones, resembling marble appearance with vertebral bodies showing classical sandwich appearance.

(haemoglobin; 7.1gm %), Leucocytosis (WBC count; $27.56 \times 10^3/\text{cu.mm}$) and thrombocytopenia (platelet: $40 \times 10^3/\text{cu.mm}$). The peripheral blood smear showed RBC's with moderate anisopoikilocytosis with both microcytic hypochromic and macrocytic RBC's. Polychromasia and 20 nucleated red cells/100 WBC's were seen (Figure 1). Leukocytosis was seen with left shift up to promyelocytes (Figure 2). However, the patient did not show any signs of sepsis.

Ultrasonography revealed mild hepatosplenomegaly. X-ray chest showed increased density of bones, with marble like appearance and vertebral bodies showing classical sandwich like appearance suggestive of osteopetrosis. (\$).

3. Discussion

Osteopetrosis is a disease of unknown etiology and overall incidence is difficult to estimate. Autosomal dominant osteopetrosis (Albers- Schonberg disease) has incidence of 5:1,00,000 births.⁵ It manifests in late childhood or adolescence, and displays the classical radiographic sign of "sandwich vertebrae" where there are dense bands of sclerosis found parallel to the vertebral endplates. The major complications affect the skeleton, causing fractures, scoliosis, osteoarthritis of the hip and osteomyelitis.⁶

Autosomal recessive osteopetrosis, also called congenital or infantile osteopetrosis has an overall incidence of about 1 in 250,000 births.⁷ The basic pathophysiological cause in both the types is failure of bone resorption by osteoclasts due to which the bones become thickened and sclerotic.

Autosomal recessive osteopetrosis (ARO) is also known as malignant infantile osteopetrosis or infantile malignant osteopetrosis (IMO). Infantile osteopetrosis, as the name suggests, starts showing symptoms in infancy. The patients may present with cytopenias, leucoerythroblastosis, and extramedullary hematopoiesis. Patients who present with early hematologic impairment, along with visual impairment have very poor prognosis. The increase in bone density paradoxically weakens the bone, causing increased risk to fractures and osteomyelitis. Signs of macrocephaly and frontal bossing become evident within first year, resulting in a typical facies. The skull changes cause cloacal stenosis and hydrocephalus, resulting in blindness, deafness and facial palsy.⁸ Bone marrow suppression is the most severe complication of ARO. Medullary haematopoiesis is impaired due to bone expansion and causes pancytopenia which can be life threatening and also leads to extramedullary haematopoiesis. Nearly 50% of the cases of infantile autosomal recessive osteopetrosis have a mutation in the TCIRG1 gene. Diagnosis is principally based on clinical and radiological findings and confirmed by genetic analysis.⁹ But as our patient was of poor socioeconomic status, the genetic analysis could not be done and was also lost for follow up.

4. Conclusion

Osteopetrosis is a rare cause of anemia caused by replacement of hematopoietic tissue by fibrous tissue. Marrow failure leads to hepatic and splenic extramedullary hematopoiesis resulting in hepatosplenomegaly. Patients who demonstrate hematologic impairment in early stages have a very poor prognosis.³ The diagnosis is usually evident by clinical and radiological assessment showing typical marble bone appearance. Genetic testing is done for confirmation and prognostication and to differentiate between different types of osteopetrosis, but is expensive and not readily available. Treatment options include stimulating the osteoclast function or replacing the osteoclasts by stem cell transplantation.

5. Conflict of Interest

None.


6. Source of Funding

None.

References

- Greer J, Foerster J, Lukens JN, Rodgers GM, Paraskevas F. Wintrobe's Clinical Hematology. 11th Edn. Lippincott Williams and Wilkins; 2003.
- Stark Z, Savarirayan R. Osteopetrosis. *Orphanet J rare Dis.* 2009;4:5. doi:10.1186/1750-1172-4-5.
- Gerritsen EJ, Vossen JM, van Loeijen A, Pals G, van Eys G. Autosomal recessive osteopetrosis: variability of findings. *J Med genet.* 1997;34(9):765–6.
- Atlas And Text Of Hematology. 4th Edn.. vol. 1. India: Arya Publishing Company; 2022. p. 60–1.
- Bollerslev J, Anderson PE. Radiological, biochemical and hereditary evidence of two types of autosomal dominant osteopetrosis. *Bone.* 1988;9(1):7–13.
- Benichou OD, Laredo JD, de Vernejoul M. Type II autosomal dominant osteopetrosis (Albers -Schonberg disease) : clinical and radiological manifestations in 42 patients. *Bone.* 2000;26(1):87–93.
- Loría-Cortés R, Quesada-Calvo E, Cordero-Chaverri C. Osteopetrosis in children: a report of 26 cases. *J Pediatr.* 1977;91(1):43–7.
- Al-Tamimi Y, Tyagi AK, Chumas PD, Crimmins DW. Patients with autosomal-recessive osteopetrosis presenting with hydrocephalus and hindbrain posterior fossa crowding. *J Neurosurg Pediatr.* 2008;1(1):103–6. doi:10.3171/PED-08/01/103.
- Elsobky TA. A case of infantile osteopetrosis: The radiological features with literature update. *Bone Rep.* 2016;4:11–6. doi:10.1016/j.bonr.2015.11.002.

Author biography

Ranjana Hawaldar, Chef  <https://orcid.org/0000-0003-4059-0781>

Shana Nikhat Khan, Pathologist

Cite this article: Hawaldar R, Khan SN. Osteopetrosis presenting as Leukoerythroblastosis in 4 month old patient: A case report. *IP Arch Cytol Histopathology Res* 2023;8(3):223-225.