

# IP Archives of Cytology and Histopathology Research

Volume - 5, Issue - 3, Year - 2020 (www.achr.co.in)

IP Archives of Cytology and Histopathology Research (ACHR) open access, peer-reviewed quarterly journal publishing since 2016 and is published under the Khyati Education and Research Foundation (KERF), is registered as a non-profit society (under the society registration act, 1860), Government of India with the vision of various accredited vocational courses in healthcare, education, paramedical, yoga, publication, teaching and research activity, with the aim of faster and better dissemination of knowledge, we will be more...

### Call for paper

We cordially invite faculty, researchers, and scholars to submission of your valuable contribution to our Upcoming issues. It is a double-blind, peer-review, and Open Access (OA) journal and accepts manuscripts as research papers, review articles, case reports, short communication, etc.

### **Manuscript Submission Guidelines**

To submit your manuscript, first-time users click the Register button from the submission portal. If you are already a registered user, log in as an author and post your manuscript for further peer-review process. Manuscripts submitted for consideration and inclusion in upcoming issues must follow https://www.achr.co.in/info/author and be submitted by 2024-12-18.

**Submit Manuscript** 

#### **Advertisement**

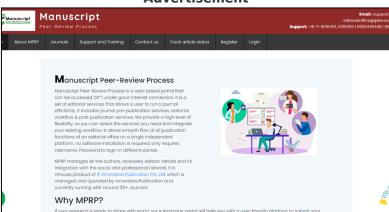

#### CONTENTS

#### **Editorial:**

**COVID -19** and thromboembolism: A story of interaction of inflammation and coagulation 186-187 *Iffat Jamal* 

Histoplasmosis of mesenteric lymphnode in an immunocompromised adult: FNAC diagnosis and its differentials 188-189

Indranil Chakrabarti

#### **Review Article:**

Molecular classification of endometrial cancers: The way forward 190-193

Indranil Chakrabarti

### **Original Article:**

A Prospective Study for comparison of diagnostic utility of Gene XPERT MTB/RIF Assay, adenosine deaminase and cytology in Tuberculous Pleural Effusion 194-198

Archana Garg, Lakshmi Agarwal, Mamta Gupta, Rishab Mathur

**Analysis of Pleural fluid cytology: A one year study in tertiary care centre 199-202**Lekha M B, Manjunatha Y A

Descriptive analysis of histopathological diagnosis of lymph node biopsies at a Tertiary Referral Center 203-208

Amrita, Vijay Yadav, Manoj Kumar Gupta, Sanjay Kumar

Diagnostic utility of imprint cytology of ovarian neoplasm: A cyto-histological comparison 209-212 Reily Ann Ivan, Kuruvilla P Chacko, Blessy Mary Thomas

Comparative evaluation of fibroscan, liver biopsy and non-invasive serum markers for assessment of hepatic fibrosis in chronic liver disease 213-218

Nisha Marwah, Renuka Verma, Gurupriya J, Praveen Malhotra, Sumiti Gupta, Sunita Singh

COVID-19 Pandemic: Implications for Oral Pathologists working in histopathology, cytology and hematology laboratories 219-223

Tabita Joy Chettiankandy, Sanpreet Singh Sachdev, Manisha Ahire Sardar, Sarang Gautam Sonawane, Ankit

Clinico-pathological study of skin adnexal tumours in a tertiary care hospital 224-228

Goutami Das Nayak, Sarojini Raman, Jayasree Rath, Kanaka Lata Dash, Urmila Senapati

Oral Lichen Planus in Kashmiri Population-a clinical prospective study 229-233

Altaf Hussain Chalkoo, Tauseefa Jan, Bashir Ahmad Wani, Rayees Ahmad Sheikh

High grade mucosal serous carcinoma of fallopian tube and serous tubal intraepithelial carcinoma (STIC) coexistent with ectopic tubal gestation 234-240

Nanigopal Bhattacharya, Soma Dasgupta, Divya Midha, Namrata Maity

#### **Case Report:**

#### Bilateral ovarian carcinoma with colorectal metastases - An unusual presentation 241-243

Kafil Akhtar, Mohd Talha, Ankita Parashar, Sumbul Warsi

#### Renal replacement lipomatosis - A rare but also underdiagnosed entity 244-247

Jyotsana Khatrri, Madhvi Sanwalka, Sumit Gupta, Niyati Sakarwal, Seema Awasthi

# Angioleiomyoma presenting as a nodular swelling of leg: Report of a rare painful benign soft tissue tumor 248-250

Monal Trisal, Mohammad Jaseem Hassan, Nehal Ahmad, Sabina Khan, Sujata Jetley

# Ultrasound guided Cytodiagnosis of primary Squamous cell carcinoma of Gall bladder- A report of two cases 251-253

Sabina Khan, Musharraf Husain, Mohammad Jaseem Hassan, Inara Abeer, Sujata Jetley

# Gastrointestinal basidiobolomycosis in children mimicking as abdominal malignancy: A rare case report 254-257

Ram Nawal Rao, Vikrant Verma, Varnika Rai, Anshima Singh

#### Primary renal squamous cell carcinoma - A rare entity 258-261

Sarita Nibhoria, Ekta Rani, Shilpa Bairagi, Aradhana Singh Hada

#### **Short Communication:**

To prevent error is sign of triumph: Quality control in surgical pathology 262-265

Rateesh Sareen, Anurag Govil, G N Gupta

## **Advertisement**

