

# IP Archives of Cytology and Histopathology Research

Volume - 5, Issue - 4, Year - 2020 (www.achr.co.in)

IP Archives of Cytology and Histopathology Research (ACHR) open access, peer-reviewed quarterly journal publishing since 2016 and is published under the Khyati Education and Research Foundation (KERF), is registered as a non-profit society (under the society registration act, 1860), Government of India with the vision of various accredited vocational courses in healthcare, education, paramedical, yoga, publication, teaching and research activity, with the aim of faster and better dissemination of knowledge, we will be more...

### Call for paper

We cordially invite faculty, researchers, and scholars to submission of your valuable contribution to our Upcoming issues. It is a double-blind, peer-review, and Open Access (OA) journal and accepts manuscripts as research papers, review articles, case reports, short communication, etc.

### **Manuscript Submission Guidelines**

To submit your manuscript, first-time users click the Register button from the submission portal. If you are already a registered user, log in as an author and post your manuscript for further peer-review process. Manuscripts submitted for consideration and inclusion in upcoming issues must follow https://www.achr.co.in/info/author and be submitted by 2025-02-05.

### Submit Manuscript

#### **Advertisement**

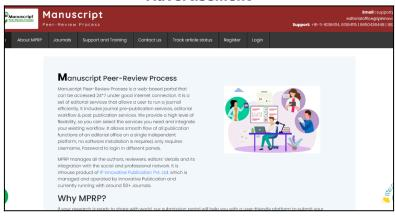

### **CONTENTS**

#### **Review Article:**

### Pediatric soft tissue tumors of head and neck - An update and review 266-273

Shruti Nayak, Amith Adyanthaya, Soniya Adyanthaya, Amarnath Shenoy, M Venkatesan

### **Original Article:**

# Immunohistochemical study of ER, PR, p53 and Ki67 expression in patients with endometrial adenocarcinoma and atypical endometrial hyperplasia 274-279

Ravi M Swami, Rachana Lakhe, Preeti Doshi, Manjiri N Karandikar, Ravindra Nimbargi, N S Mani

#### Cytomorphological study of lymph node lesions 280-282

Hiral J Majithia, Chandrika Algotar, Tejas Chokshi, Neelaba K Mori, Siddharth Ghelani

# Cytohistological correlation of salivary gland tumours with emphasis on Milan system for reporting: A novel step towards internal quality assurance 283-287

Anandraj Vaithy.K, ATM Venkat Raghavan, E.S Keerthika Sri, K.R Umadevi

# Evaluation of diagnostic utility of Acridine orange staining using fluorescence microscopy in lung cancers: A diagnostic test evaluation 288-294

Dhabale Mukund Y, Gadkari Rasika U

# Lymph node tissue thyroglobulin washout measurement in metastatic papillary thyroid carcinoma 295-301

Luis E. Barrera-Herrera, Viviana Barrera-Penagos, Mauricio A Palau-Lázaro, Humberto Rivera-Gonzalez, Deyanira González-Devia, Jose A Hakim-Tawil, Javier A Romero-Enciso, Paula A Rodriguez-Urrego

### Extranodal non-Hodgkin's lymphoma: A case series at a tertiary care hospital 302-305

Ravi Swami, Shashank Singh, Pomilla Singh, N S Mani, M N Karandikar

#### **Case Report:**

# Placental mesenchymal dysplasia associated with mesenchymal hamartoma - A case report 306-308

Anitha Wilson, Feroze M, Sindhu K Bhaskaran

# Granular cell tumor of nasal cavity: An uncommon occurrence with review of literature 309-311 Punam Prasad Bhadani, Iffat Jamal

### Amelanotic melanoma: A challenging cytological diagnosis- A case series 312-316

Sumbul Warsi, Mohd. Talha, Fauzia Talat Ekram, Kafil Akhtar

#### Angiolymphoid hyperplasia with eosinophilia - A case report 317-319

Priyadharsini J, Partho Protim Barman, Priyatharsini Pari

#### Gestational choriocarcinoma: Report of two cases 320-322

Ram Nawal Rao, Tejasvi Sharma, Vikrant Verma, Anshima Singh

### Spindle cell carcinoma of the parotid- A rare case entity with review of literature 323-326

Kafil Akhtar, Sumbul Warsi, Fauzia Talat, Mohd Talha

### A case of acute leukaemia with extramedullary haematopoies is in spleen and lymph nodes 327-330

Mufeedha Abubaker, Sathi P P

Carcinoma of unknown primary: Extensive search for the culprit-A rare case entity 331-333 Dhiraj B Nikumbh, Parvez Mujawar, Roopali D Nikumbh

### **Short Communication:**

Pelvic actinomycosis: A diagnostic dilemma 334-336

Lubna Rafiqi, Sangita Keskar

## **Advertisement**

