

IP Archives of Cytology and Histopathology Research

Volume - 8, Issue - 1, Year - 2023 (www.achr.co.in)

IP Archives of Cytology and Histopathology Research (ACHR) open access, peer-reviewed quarterly journal publishing since 2016 and is published under the Khyati Education and Research Foundation (KERF), is registered as a non-profit society (under the society registration act, 1860), Government of India with the vision of various accredited vocational courses in healthcare, education, paramedical, yoga, publication, teaching and research activity, with the aim of faster and better dissemination of knowledge, we will be more...

Call for paper

We cordially invite faculty, researchers, and scholars to submission of your valuable contribution to our Upcoming issues. It is a double-blind, peer-review, and Open Access (OA) journal and accepts manuscripts as research papers, review articles, case reports, short communication, etc.

Manuscript Submission Guidelines

To submit your manuscript, first-time users click the Register button from the submission portal. If you are already a registered user, log in as an author and post your manuscript for further peer-review process. Manuscripts submitted for consideration and inclusion in upcoming issues must follow https://www.achr.co.in/info/author and be submitted by 2025-01-17.

Submit Manuscript

Advertisement

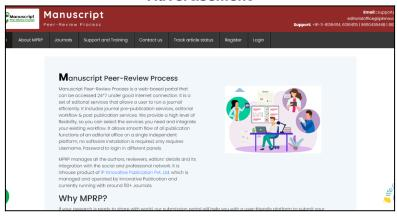

CONTENTS

Editorial:

An unusual presentation of jejunal mass 1-2

Dhiraj B Nikumbh

Original Article:

Metastatic nasopharyngeal carcinoma presenting with palpable neck nodes-A look at clinical presentation and literature review on screening 3-9

Nounechutuo Miachieo, Nito Yepthomi*, Shirley T Leivon, Khrutsozo Kikhi, Clement Momin

Importance of P16ink4a marker in oral neoplasms 10-13

Uma Rani Pallivilla, Gudeli Vahini*, Anjana Priyanka Aluri, Rajendra Prasad Jalagam

Spectrum of cytomorphology in palpable head and neck lesions in a zonal care centre & its diagnostic utility 14-18

Dayal Singh Bisht*, Sunita Bisht

Role of FNAC in the diagnosis of lymph node malignancies - An institutional experience 19-22 Chhavi Gupta, Rajat Gupta, Subhash Bhardwaj

A study on diagnostic and prognostic significance of laboratory parameters and its correlation with HRCT of lung in Covid-19 patients 23-28

Radha Mohan Meena, Rajeev Saxena, Lakshmi Agarwal*, Nidhi Agarwal, Sakshi Singh

Cytological, cell block and immunohistochemical analysis of spectrum of malignant pleural effusion with special reference to non-small cell lung carcinoma: A hospital based study of North East India 29-34

Junu Devi, Nayana Bora*, Basanta Hazarika

Immunoexpression of TGF-β: An utility marker in hansen's disease 35-39

Sumbul Warsi, Fatma Lubna, Mohammad Adil, Kafil Akhtar*

Role of fine needle aspiration cytology in the diagnosis of cutaneous and subcutaneous swellings 40-43

Chhavi Gupta*, Rajat Gupta, Subhash Bhardwaj

A case series of comparative study of two cell block methods 44-49

Lalita Yoganand Patil, Prasad Santosh Charpe*, Meenakshi Bala Subhramanian, Kallappa Dodake, Shruti Lande, Bharati Rajgadkar

Case Report:

Gliomatosis peritonei associated with mature cystic teratoma - A case report 50-52

Riya Zambare*, Anitha Padmanabhan, Madhu Chaturvedi

Clear cell adenocarcinoma of posterior urethra- A rare histological subtype of female genitourinary cancer 53-55

Prachi*, Hema Malini Aiyer

Immunohistochemical markers in differential diagnosis of endometrial stromal sarcoma and leiomyosarcoma in an endometrial polyp: A case report 56-59

Shana Nikhat Khan, Ekta Patidar, Ranjana Hawaldar*

Unusual site of a common skin lesion - Seborrheic keratosis 60-62

Neelam Gupta, Sarah Arnestina*, Sanjeev Uppal

Brown tumor of the rib associated with primary hyperparathyroidism misdiagnosed as metastatic deposit - A case report 63-65

Vandana Gite, Ankita Majumder*, Maruti A. Dhakane

Tuberculous osteomyelitis in body of mandible: A case report 66-69

Gaurav Gupta*, D.K Gupta, Priyanka Gupta, Neeraj Chandra, Devanshi Sankhla, Kuldeep Singh Rana

Short Communication:

Urethral rhinosporidiosis - A case report 70-72

Maruti A Dhakane, Vandana Gite, Ankita Majumder*

Advertisement

