

IP Archives of Cytology and Histopathology Research

Volume - 8, Issue - 3, Year - 2023 (www.achr.co.in)

IP Archives of Cytology and Histopathology Research (ACHR) open access, peer-reviewed quarterly journal publishing since 2016 and is published under the Khyati Education and Research Foundation (KERF), is registered as a non-profit society (under the society registration act, 1860), Government of India with the vision of various accredited vocational courses in healthcare, education, paramedical, yoga, publication, teaching and research activity, with the aim of faster and better dissemination of knowledge, we will be more...

Call for paper

We cordially invite faculty, researchers, and scholars to submission of your valuable contribution to our Upcoming issues. It is a double-blind, peer-review, and Open Access (OA) journal and accepts manuscripts as research papers, review articles, case reports, short communication, etc.

Manuscript Submission Guidelines

To submit your manuscript, first-time users click the Register button from the submission portal. If you are already a registered user, log in as an author and post your manuscript for further peer-review process. Manuscripts submitted for consideration and inclusion in upcoming issues must follow https://www.achr.co.in/info/author and be submitted by 2025-02-05.

Submit Manuscript

Advertisement

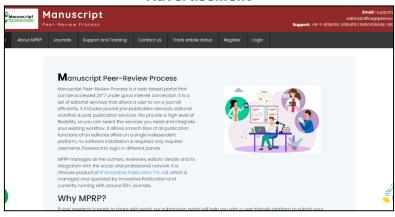

CONTENTS

Editorial:

Gastric duplication Cyst in a Child - An insight 148-150

Dhiraj B Nikumbh*, Sudhir Singhavi, Roopali D Nikumbh

Review Article:

Precursor lesions of lung tumors 151-155

Indranil Chakrabarti*, Sujaya Mazumder

Transitional meningioma benign who grade 1 tumor-A case and review of the literature 156-160 Sunil V Jagtap*, Loknath Srimanto Sarkar, Shubham S Jagtap

Assessment of immunohistochemical expression of claudin-1 in oral squamous cell carcinoma and its clinicopathological correlation 161-168

Poonam Rajendra Zanwar*, Jayanti Govind Humbe, Jyoti Dilip Bhavthankar, Mandakini Subhash Mandale, Priyanka Sanjay Pachpande

Original Article:

Reporting breast fine needle aspiration cytology using the international academy of cytology Yokohama system: Experience in a tertiary care centre 169-179

Karthik Dhandapani*, Sunitha Shankaralingappa, Trupti Patel, Sangita Vanik, B R Nagarjun, Udaya Sundarajan

Assessment of programmed cell death ligand- 1 (PD-L1) expression in oral potentially malignant disorders and oral squamous cell carcinoma - An immunohistochemical study 180-188

Priyanka S Pachpande*, Mandakini S Mandale, Jyoti D Bhavthankar, Jayanti G Humbe, Poonam Zanwar

Histopathological spectrum of fungal infections in COVID 19 cases - A retrospective observational study 189-194

Rakesh Rajiv Patkar, Shilpa Mishra*

Revisitation of thyroid lesions in natives from hilly region: A four years perspective 195-199 Brijesh Thakur*, Jyotsna Bhateja, Sanjay Kaushik, Seema Acharya

Clinical and cytohistomorphological evaluation of peripheral nerve sheath tumours with special reference to immunohistochemical diversity in a tertiary care hospital 200-205

Asfa Shams*, Veena Maheshwari, Nishat Afroz

Androgen receptor study in children with hypospadias in comparison with children with normal genitalia 206-209

Shreyas Rai, Adarsh Sanikop, Shridhar Ghagane, RB Nerli*

Case Report:

A rare case of actinomycosis in routine fnac of the face in a tertiary care center in Central India 210-212

Puja Singh*, Meena Singrol, Amar Gangwani

Malignant struma ovarii- Report of a rare case 213-215

Chhaya Shevra*, Himanshu Kumar

Secretory carcinoma of breast: No more a juvenile tumor 216-219

Swati Smita Sahoo, Deepika Mishra, Meenakshi Mohapatro*, Milan Tripathy, Prasant Kumar Das, Fakir Charan Munda, Shushruta Mohanty, Alkananda Balbantray

Common tumor with uncommon presentation- Immunohistochemistry, Answered the bell 220-222 Kempula Geethamala*, Meena N Jadhav, Ashwini Jambagi, Rekha M Haravi

Osteopetrosis presenting as Leukoerythroblastosis in 4 month old patient: A case report 223-225 Ranjana Hawaldar*, Shana Nikhat Khan

A rare case of pleomorphic adenoma of the nasal cavity 226-228

Ranbeer Singh, Pooja Arora, Tejasvita Singh, Puja Singh*

Case Series:

A clinico-histopathological study of skin appendageal tumours in a tertiary health care centre in western Odisha- A case series 229-233

Pragnya P. Mishra*, Puspanjali Sahu, Sarita Panigrahi, Smruti Ranjan Hota, Priya Kumari, Premanand Panda

Advertisement

