

IP Archives of Cytology and Histopathology Research

Volume - 9, Issue - 1, Year - 2024 (www.achr.co.in)

IP Archives of Cytology and Histopathology Research (ACHR) open access, peer-reviewed quarterly journal publishing since 2016 and is published under the Khyati Education and Research Foundation (KERF), is registered as a non-profit society (under the society registration act, 1860), Government of India with the vision of various accredited vocational courses in healthcare, education, paramedical, yoga, publication, teaching and research activity, with the aim of faster and better dissemination of knowledge, we will be more...

Call for paper

We cordially invite faculty, researchers, and scholars to submission of your valuable contribution to our Upcoming issues. It is a double-blind, peer-review, and Open Access (OA) journal and accepts manuscripts as research papers, review articles, case reports, short communication, etc.

Manuscript Submission Guidelines

To submit your manuscript, first-time users click the Register button from the submission portal. If you are already a registered user, log in as an author and post your manuscript for further peer-review process. Manuscripts submitted for consideration and inclusion in upcoming issues must follow https://www.achr.co.in/info/author and be submitted by 2025-02-05.

Submit Manuscript

Advertisement

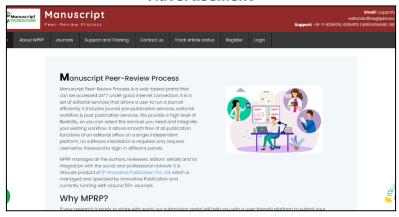

CONTENTS

Editorial:

Changing dimensions and prospective in Pathology 1

Dhiraj B Nikumbh*

Review Article:

Gallbladder metastasis of clear cell renal cell carcinoma: A case report and review of literature 2-8

Sankar K, Anil Sharma, Ekta Rahul

The indeterminate categories of the Milan system for reporting salivary gland cytopathology (MRSGC): A minireview 9-16

Indranil Chakrabarti*, Sujaya Mazumder

Original Article:

Histopathological spectrum of gastrointestinal lesions - In a tertiary care centre 17-22

Parvathidevi GK*, Chaithra H, Sriharsha HV

Assessment of immunohistochemical expression of trophoblast cell surface antigen 2 (Trop 2) in oral squamous cell carcinoma and its clinicopathological correlation 23-29

Nidhi Kaushal, Mandakini S Mandale, Jayanti G Humbe, Vaishali Anil Nandkhedkar, Savita Prashant Wagh, Priyanka S Pachpande

The diagnostic utility of cell block as an adjunct to routine cytology 30-37

Yopovinu Rhutso, Shiraj Ahmed, Tarali Pathak*

Histopathological study of lungs, kidney and spleen in death due to burns 38-44

Malini N, Nandini S Nayaka*, Gajanan H Nayaka

Case Report:

Dermatopathological diagnosis of porphyria cutanea tarda - Two case reports 45-48

Chatura KR*, Swapnika Goud G, Monish Ram S D

A rare case report ofIntracholecystic papillary-tubular neoplasm of the gall bladder 49-52

Sradha Kunhikoloth*, K.K Suresh, Swapnika Goud G

T cell histiocyte rich large B cell lymphoma presenting as suppurative lymphadenitis causing a diagnostic pitfall 53-55

Lakshmi Agarwal*, Aanchal Bishnoi, Ridam Jain, Rajeev Saxena

A case of diabetic mastopathy: An unusual breast lesion mimicking cancer in type 1 diabetes mellitus 56-58

Sheethal Joseph Joseph*, Manjani Sekar, Jamunarani Srirangaramasamy, Rejla Rahim

Inflammatory myofibroblastic tumor of urinary bladder in young male: A case report and literature review 59-61

Jigna Jerambhai Kalariya*

Syringocystadenocarcinoma Papilliferum: A rare Pathological entity 62-64

Bhakti Dad, Dhiraj Nikumbh*, Manjusha Tambse

Advertisement

